

Selected Pictures of Mercy Malaysia –Malaysian Orthopaedic Association collaboration in Ormoc Jan 4th – 17th 2014



Fig 1. Crowded wards with orthopaedic patients overflowing into Ormoc District Hospital's corridors



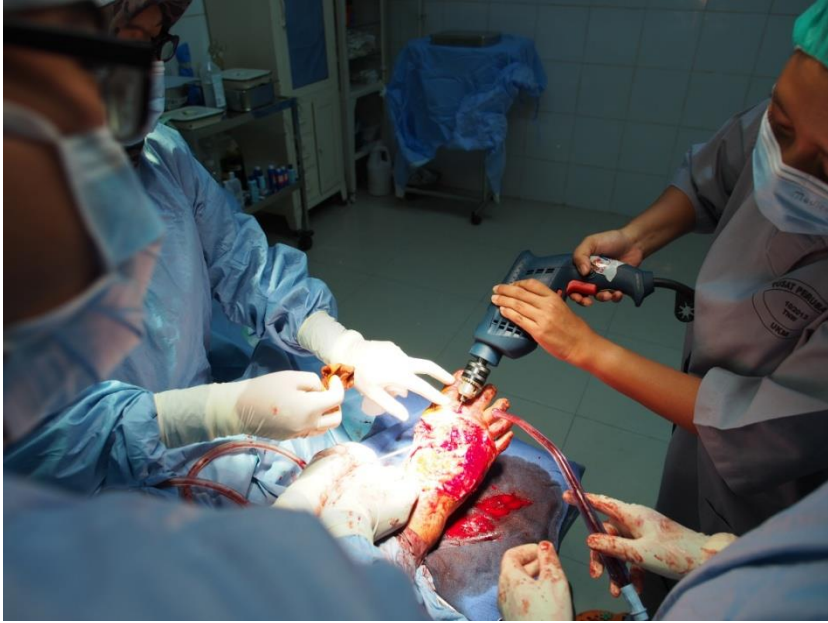

Fig 2. Debridement and K-wiring of open fracture of 2nd and 3rd right metatarsals by Dr Amir, Hazla and Shalimar



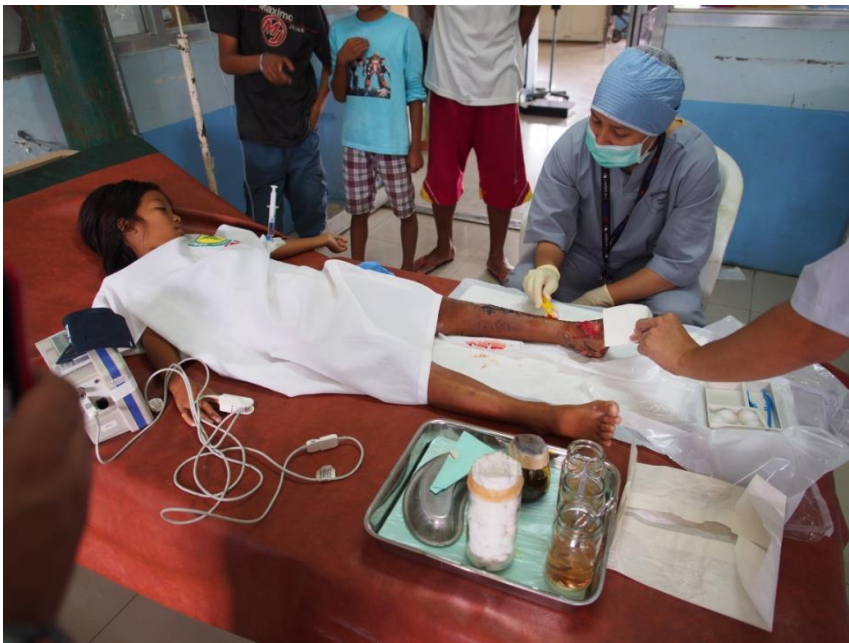

Fig 3. Wound debridement of left leg by Dr Hazla



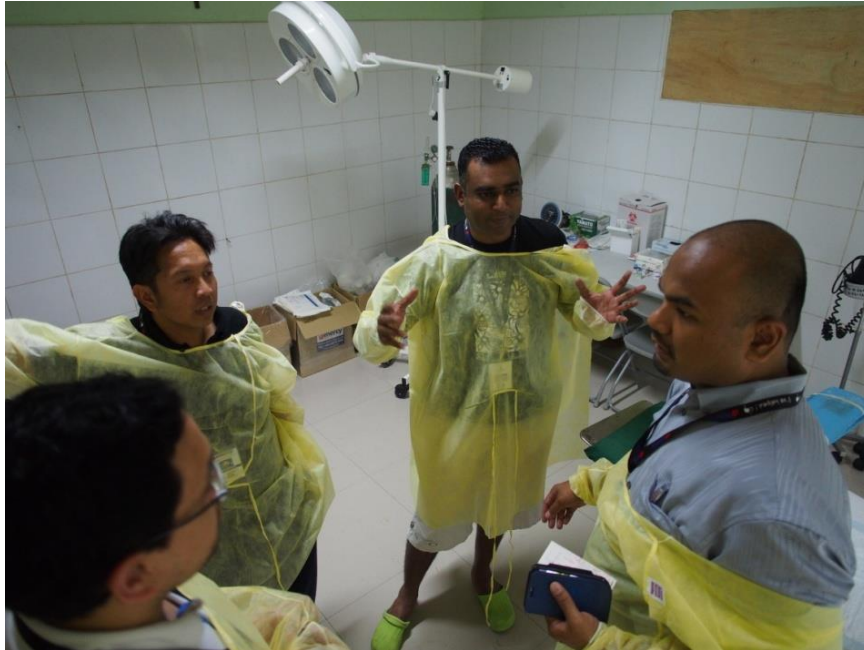

Fig 4. Organising next day's OT list together with equipment (Dr Ashraff, Ilyas, Mafeitz and SN Zul)



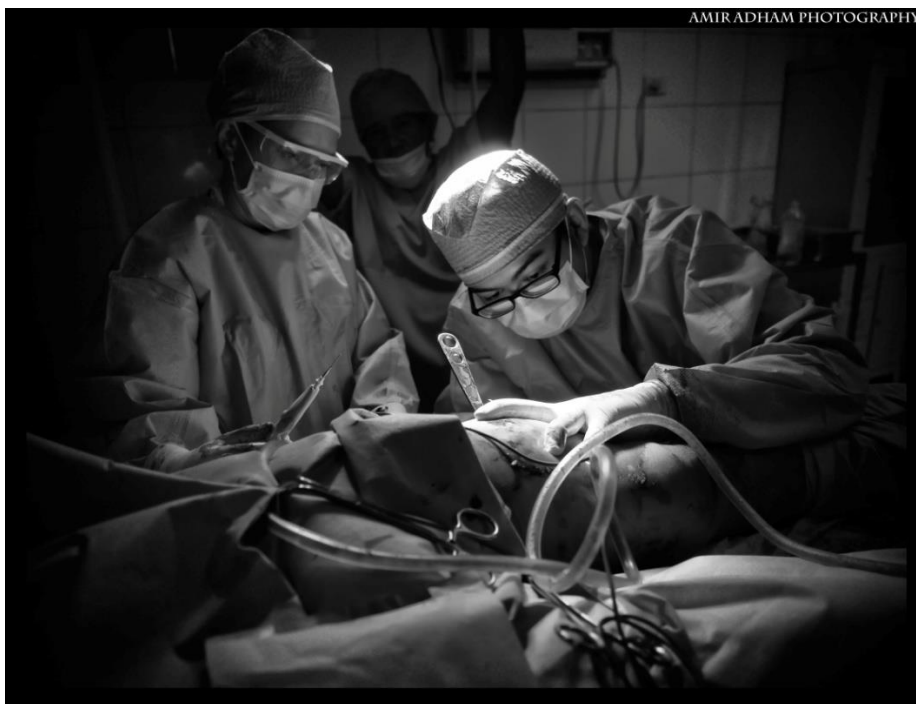

Fig 5. Plating of right femur by Dr Hazla and Amir